Print ISSN: ISSN 2631-567X

Online ISSN: ISSN 2631-5688

Website: https://www.eajournals.org/

Publication of the European Centre for Research Training and Development-UK

Hepato and Reno Protective Effect of the Methanolic Leaf Extract of *Punica Granatum L*. On Ccl4 Exposed Wistar Albino Rats

B. Babagana, B. B. Shehu, A. Daja and M. A. Gadaka.

Department of Biochemistry, Faculty of Science, University of Maiduguri,

P. M. B. 1069, Maiduguri, Nigeria

doi: https://doi.org/10.37745/ijddeoh.18/vol5n21530 Published November 21 202

Citation: Hepato B., Shehu B., and Daja A. and. Gadaka M.A. (2023) Reno Protective Effect of the Methanolic Leaf Extract of Punica Granatum L. On Ccl4 Exposed Wistar Albino Rats.

ABSTRACT: This study therefore evaluated the hepato and reno protective effect of the methanolic leaf extract of Punica granatum against carbon tetrachloride (CCL_4) in wistar albino rats. In acute toxicity test, methanolic leaf extract of Punica granatum were administered orally using rats of both sexes weighing between 80-200g, fourty (40) albino rats were divided into eight (8) groups of five (5) rats each (A-H). groups A, B and C served as normal, negative and positive control groups repectively, groups D and E served as treatment groupsat doses of 200mg/kg and 400mg/kg body weights respectively, groups F, G and H are extract groups at 200mg/kg, 400mg/kg and 800mg/kg body weights respectively. In sub-acute study, the wistar albino rats were daily administered orally with methanolic leaf extract of Punica granatum at doses of 200, 400 and 800mg/kg body weights for 28days. They were weighed on the first day and after every 7 days during treatment with the extract. Signs of toxicity were also observed after 28 days. The rats were sacrificed and blood samples taken for full biochemical and haematological assessment and a histopathology of the liver and kidney. These assessments were carried out using different standard scientific methods described. No death was recorded within 24hours after oral administration at extract dose of 5000mg/kg body weight in acute toxicity (LD₅₀). In the sub-acute study, the extract did not exhibit any significant difference (P < 0.05) on haemoglobin in all the tested doses. This study revealed that the administration of CCL4 elevated serum levels of ALAT (151.25±5.25), ASAT (235.25±27.37), ALP (45.45±0.56), urea (47.22±6.10) and creatinine (1.61±0.17) whereas levels of albumin (15.40 ± 0.05) and electrolytes (Na+, K and HCO₃) were decreased. The extract ameliorated the detrimental effects of CCL4 and corrected all examined biomarkers toward the control values where ALAT (122.33±6.36), ASAT (198.33±1.33), ALP (34.10±5.40), urea (22.82±2.32) and creatinine (0.74±0.08) whereas levels of albumin (21.04 \pm 0.22) and electrolytes (Na+, K and HCO₃) at treatment group 200mg/kg. Treatment with extract at 400mg/kg body weight resulted in even more significant decrease in the elevated serum levels and increased levels in the parameters observed. Weights of internal organs (liver and kidney) were also recorded. Data was analysed and expressed as mean ±SD and statistically analysed using ANOVA with SPSS. Histopathological studies revealed no abnormalities in liver and kidney in treated Rats. The liver tissue displayed normal hepatocytes without any enlargement in sinusoidal vein, central vein, and portal triad in all treated groups compared to control (Plate 1). Kidney micrograph revealed normal architecture of glomerulus and Bowman's capsules with no degeneration, necrosis, or inflammation (Plate 2). Thus, histological evaluation indicated that the extract did not have any adverse effect on morphology of the tissues and these observations supported the biochemical results mentioned above. The present study concluded that methanolic leaf extract of Punica granatum plays a protective role against CCL4 induced liver and kidney damage in rats.

KEY WORDS: *Punica granatum*, CCL₄, LD₅₀, biochemical parameter, hematological parameter, histopathological parameter.

Print ISSN: ISSN 2631-567X

Online ISSN: ISSN 2631-5688

Website: https://www.eajournals.org/

Publication of the European Centre for Research Training and Development-UK

INTRODUCTION

The pomegranate, botanical name '*Punica granatum*', is a fruit bearing deciduous shrub that contains thousands of health benefits. This fruit is mentioned three times in the holy Qur'an as it is grown in the garden of paradise, thus showing its advantage and privilages as fruits that are beneficial to human beings. In English terms, the pomegranate is known as the '*Pomegranate*' and '*al- Rumman*' or '*al- Rummanah*' in Arab.(Munirah, 2011.) in older times, the fruit considered in old testament of the Bible, the Jewish Torah, and the Babylonian Talmud as a sacred fruit conferring powers of fertility, abundance, and good luck.(Akhlaghi and Band, 2009.)

The pomegranate contains several major active components including flavonoids.(Jurenka, 2008; Marhari et.al., 2014; Suranto & Terbukti, 2011; Arun & Singh, 2012; Yasoubi, 2007). The benefits of flavonoids are as antibacterial, antiviral, anti-insecticide and anti-inflammatory while the tannin substances as hemostatic, antibacterial, antioxidant and anti-inflammatory (Prashanth et.al., 2001.) Carbon tetrachloride (CCl₄) is an extensively studied xenobiotic that induces lipid peroxidation and toxicity (Jeon et al., 2003). Liver cell injury induced by CCl4 involves initially the metabolism of CCl₄ to trichloromethyl (CCl₃) free radical by the mixed function oxidase system of the endoplasmic reticulum. The secondary mechanism could involve the generation of toxic products arising directly from CCl4 metabolism or from peroxidative degeneration of membrane phospholipids, and causes functional and morphological changes in the cell membrane leading to accumulation of lipid-derived oxidants causing liver injury. Moreover, reactive oxygen intermediates (ROIs) generated in the hepatocytes as by-products of CCl₄ metabolism and excess of ROIs, oxidative stress, contribute to cell injury. CCl₄ induced damage also produces alteration in the antioxidant status of the tissues, which is manifested by abnormal histopathological changes. Several studies have previously demonstrated that antioxidants prevent CCl₄ toxicity, particularly hepatotoxicty, by inhibiting lipid peroxidation and increasing antioxidant enzyme activities (Kumaravelu et al., 1995). The increased cost and side effects of drugs associated with the treatment of Liver and Kidney diseases coupled with increase in morbidity necessitated the search for safer and protective measures to avoid toxicity. Different parts of Punica granatum L. were scientifically tested for their medicinal properties by previous workers worldwide, but little information is available on the leaves particularly in Nigeria. The aim of this study is to determine the hepato and reno protective effect of the methanolic leaf extract of Punica Granatum L. on some liver and kidney biochemical indices and organ histology in wistar albino rats.

MATERIALS AND METHODS

Chemicals

Reagents and chemicals used for the experiment are of analar grades. Assay kits for AST, ALT, ALP and Albumin were bought from RANDOX laboratories, India. All other reagents and chemicals were purchased from various manufacturers.

Print ISSN: ISSN 2631-567X

Online ISSN: ISSN 2631-5688

Website: https://www.eajournals.org/

Publication of the European Centre for Research Training and Development-UK

Plant collection and identification

The fresh leaves of pomegranate were collected from Botanical garden, University of Maiduguri, Borno State, Nigeria and it was identified by a plant taxonomist at the Department of Biological Sciences, University of Maiduguri, Nigeria.

Preparation of plant materials

Following collection, the fresh leaves of *Punica granatum Linn* was washed and shade dried. It was then ground into fine powder using mortar and pestle at the research laboratory, Biochemistry Department, University of Maiduguri, Borno State, Nigeria. It was sieved to remove debris and coarse plant materials. A powder form of the leaves was stored under laboratory condition prior to extraction.

Methanolic extract preparation

About 500g powder of *Punica granatum Linn* leaf was extracted with one liter of 70% methanol using Soxhlet extractor, the extract was then concentrated to dryness at low temperature on a rotary evaporator. The percentage yield of the extract was 13.54%.

Acute toxicity Study:

The acute toxicity study was conducted in accordance with Lorke's method (Lork, 1983). The study was conducted in two phases using a total of twelve albino rats. In the first phase, nine rats were divided into 3 groups of 3 rats each. Groups 1, 2 and 3 animals were given 10, 100 and 1000 mg/kg body weight (b.w.) of the extract, respectively, to possibly establish the range of doses producing any toxic effect. Each rat was given a single dose after at least 5 days of adaptation. In addition, a fourth group of three rats was set up as control group and animals in the group were not given the extract.

In the second phase, further specific doses (1600, 2900 and 5000 mg/kg b.w.) of the extract were administered to three rats (one rat per dose) to further determine the correct LD_{50} value.

Hepato and reno protective effect of PGMLE

In vivo Experimental Design

Following acclimatization, a total of 40 healthy albino rats were divided into eight groups (A -H) of five animals each. The control group (A) was administered with normal feed and water *ad libitum*, Negative control group (B) was administered with Carbon tetrachloride with No treatment, positive control group (C) was administered with a standard drug (Silymarin 6mg/kg) + Carbon tetrachloride, Treatment groups (D and E) were administered methanolic leaf extract of *Punica granatum* + Carbon tetrachloride at 2 different doses (200mg/kg and 400mg/kg body weights respectively), Extract groups (F, G and H) were administered with methanolic leaf extract of *Punica granatum* at different doses (200mg/kg and 800mg/kg body weights respectively). The administrations were done orally.

Print ISSN: ISSN 2631-567X

Online ISSN: ISSN 2631-5688

Website: https://www.eajournals.org/

Publication of the European Centre for Research Training and Development-UK

Serum Biochemical Parameter

Alanine aminotransferase (ALT) and Aspartate aminotransferase (AST) were determined by the Reitmen-Frankel colorimetric method (Reitman and Frankel, 1957), Alkaline phosphatase (ALP) was determined by Phenolphthalein monophosphate method (Klein *et al.*, 1960), Serum albumin was determined by the standard method described by Doumas, 1971. (liver damage) and Urea was determined by the modified method of (Searcy *et al.*, 1967) and Creatinine by the modified Jaffe method (Blass *et al.*, 1974) using the Quimica Clinica Applicada (QCA) test kit and electrolytes (Na+ and K+ were analyzed using flame emission spectrophotometric method (Tietz *et al.*, 1996) and HCO3 was estimated by titrimetric method of Davidson and Henry, 1970) (kidney damage) were analysed in the laboratory.

Determination of Haematological Parameters

Haematological parameter (Haemoglobin concentration) was determined every 4 days according to standard methods (Brown, 1976; Coles, 1986).

Measurement of relative organ weight

Liver and kidney were carefully dissected out and weighed separately. The relative organ weight of each animal was then calculated as follows:

Relative organ weight = absolute organ weight (g)/body weight of rat on sacrifice day (g) \times 100

Histopathological processing

The dissected Livers and Kidneys were grossly examined for surface smoothness, colour change, and any abnormal growth, and then immediately fixed in 10% neutral buffered formalin for histological examination. The Organs (Liver and Kidney) were processed using automated tissue processor. The tissues were embedded into paraffin blocks. The tissues were sectioned at 4 μ m thickness and stained with hematoxylin and eosin (H&E) stain according to the histopathology laboratory work procedure and safety guidelines of UMTH Pathology Department using Haematoxylin and Eosin staining (Mkri *et al.*, 2011).

RESULTS

Acute Toxicity Test

Acute toxicity study conducted showed no sign of toxicity and/or mortality with the first phase dose of (10, 100 and 1000 mg/kg) and the second phase dose of 1600, 2900 and 5000 mg/kg of the methanolic leaf extract of *Punica granatum L*. administered orally. There was no sign of toxicity or death in rats during the 24hours of observation including autonomic effects (perspiration, defeaecation, inconsistent urination and salivation). In addition there was no sign of central nervous system intoxication (lethargy, drowsiness, restlessness, convulsions and coma). Therefore, the LD₅₀ could not be calculated and it is possibly higher than 5000 mg/kg body weight. (Table1).

Print ISSN: ISSN 2631-567X

Online ISSN: ISSN 2631-5688

Website: https://www.eajournals.org/

Publication of the European Centre for Research Training and Development-UK

The change in mean body weight in rats (80 - 200g) after 28days are presented in Table 2. A general increase in physical activities, food and water intake were observed for all the animals during the feeding experiment. There was initial increase in weight which was sustained. Body weights of animals gradually increased in all groups during the 1st, 2nd and 3rd weeks of treatment and feeding but then suddenly dropped at the 4th week prior to induction with Carbon Tetrachloride due to the starvation for 24hours. Although, the change in body weights is not significantly different at P<0.05.

ALT which was elevated by Carbon tetrachloride in group 2 (Negative control) with a value of 151.25±5.25 was significantly reduced at P<0.05 by the plant extract at doses 200mg/kg and 400mg/kg with values of 122.33±6.36 and 125.33±5.36 respectively when compared with the normal control group indicating hepatoprotection, although, there is no significant difference between the positive control group 3 (silymarin) with value of 152.67±1.67 and the treatment group 4 at dose 200mg/kg. AST level was also elevated on the administration of CCL₄ with a higher value of 235.25±27.37 when compared to the normal control (89.33±12.99) and treatment groups at doses 200mg/kg and 400mg/kg (198.33±1.33 and 135.00±20.50 respectively) and ALP which was also elevated at Negative control group 45.45±0.56 when compared to the normal control and treatment groups was significantly reduced at P<0.05 by the plant extract at both 200mg/kg and 400mg/kg body weights. There was a large decrease in serum Albumin in Rats treated with Carbon tetrachloride (15.40 ± 0.05) . This indicates possible compromise in the synthetic capacity of the liver. Punica granatum methanolic leaf extract was able to prevent this and boost both the structural and functional integrity of the liver, this was seen in the treatment groups where levels were increased to 21.04±0.22 and 21.41±0.56 at doses of 200mg/kg and 400mg/kg respectively. (Table 3).

The decrease in creatinine level was found to be significant at p<0.05, only in the groups administered *Punica granatum* leaf extract at 200mg/kg and 400mg/kg (0.74 ± 0.08 and 0.70 ± 0.04 respectively) compared with the control (0.31 ± 0.21) after 28 days. These levels where significantly increased at the negative control group (1.61 ± 0.17). (Table 4).The administration of *Punica granatum* leaf extract at doses 200mg/kg and 400mg/kg body weight produced significant increase in Hb with values of 9.67±0.19 and 10.22±0.11 respectively which is similar to that of the normal control (10.78 ± 0.62) as compared to the negative control which has a lower value of 8.17±0.44. (Figure 1).

Print ISSN: ISSN 2631-567X

Online ISSN: ISSN 2631-5688

Website: https://www.eajournals.org/

Publication of the European Centre for Research Training and Development-UK

Table 1.0: Lethal dose (LD₅₀) of the Methanolic Leaf Extract of *Punica granatum* in Wistar Strain Albino Rats.

Groups	Dose (mg/kg)	Mortality Ratio	% Survival
st Phase		-	
1	10	0/3	100
2	100	0/3	100
3	1000	0/3	100
2 nd Phase			
1	1600	0/1	100
2	2900	0/1	100
3	5000	0/1	100

The Lethal Dose (LD₅₀) was \geq 5000 mg/kg body weight

Effect of the Methanolic Leaf Extract of *Punica granatum L*. on the Weekly Body weight in Wistar Strain Albino Rats exposed to Carbon tetrachloride.

The body weight of the animals gradually increased from week one to week three, but a slight decrease in the weight was observed after administering Carbon tetrachloride and starving the animals for 24 hours at week four (Table 2).

Table 2: Effect of the Methanolic Leaf Extract of *Punica granatum* on the Weekly Body weight in Wistar Strain Albino Rats (g) exposed to CCl₄ after 28 days of oral administration.

Group	Initial	Week 1	Week 2	Week 3	Week 4
Normal control	116.00 ± 22.24^{a}	$121.80\pm25.37^{\mathrm{a}}$	128.07 ± 23.15^{a}	137.17 ± 20.49^{a}	140.07 ± 17.72^{a}
group					
Negative	137.48 ± 11.33^a	138.65 ± 13.33^{a}	141.00 ± 13.88^{a}	150.85 ± 14.53^{a}	140.10 ± 11.96^{a}
control group					
(CCl_4)					
Positive control	$148.80\pm9.72^{\mathrm{a}}$	156.00 ± 9.45^{a}	$157.40\pm9.96^{\mathrm{a}}$	160.93 ± 10.44^{a}	145.40 ± 10.91^{a}
group (standard					
drug silymarin)					
$+ CCl_4$					
Treatment	90.90 ± 15.22^{a}	94.80 ± 17.44^{a}	99.07 $\pm 16.72^{a}$	109.07 ± 17.27^{a}	116.53 ± 17.89^{a}
group					
(200 mg/kg) +					
CCl_4					
Treatment	107.63 ± 27.42^{a}	109.47 ± 27.42^{a}	115.10 ± 25.61^{a}	124.57 ± 23.61^{a}	119.37 ± 17.93^{a}
group					
(400 mg/kg) +					
CCl_4					
Extract group	114.90 ± 33.45^{a}	116.27 ± 33.77^{a}	124.67 ± 31.55^{a}	$130.80 \pm 31\ 70^{a}$	133.73 ± 28.82^{a}
(200mg/kg)					
Extract group	154.50 ± 26.50	176.10 ± 27.90	176.65 ± 28.25	178.05 ± 27.65	177.70 ± 21.50
(400mg/kg)					

Print ISSN: ISSN 2631-567X

Online ISSN: ISSN 2631-5688

Website: https://www.eajournals.org/

Publication of the European Centre for Research Training and Development-UK

Extract group 88.33 \pm 7.52^a 84.27 \pm 6.55^{ac} 96.57 \pm 6.33^{ab} 106.07 \pm 5.98^{ad} 110.60 \pm 7.36^b (800mg/kg)

Values are presented as mean \pm SEM, n = 5 along the raw

Values with different superscript horizontally are significantly different (P < 0.05)

Effect of the Methanolic Leaf Extract of *Punica granatum L*. on some serum Biochemical Parameters (Liver Function Test) in of Rats exposed to Carbon tetrachloride

The results of this study showed that Carbon tetrachloride caused the activities of AST, ALT and ALP at P< 0.05 and caused a reduction in the serum level of Albumin (P<0.05) compared to those of the control animals (Table 3). The methanolic leaf extract of *Punica granatum L*. reduced the levels of these enzymes and increase the level of Albumin to different extents at different doses of the extract to levels similar to those of the control group.

aunninstration.				
Groups	ASAT (µ/L)	ALAT (µ/L)	ALP (μ/L)	Albumin (g/dl)
Normal control	89.33 ± 12.99^{ae}	63.67 ± 3.33^a	$9.45\pm0.84^{\rm a}$	$50.60\pm3.68^{\mathrm{af}}$
group				
Negative control	235.25 ± 27.37^{b}	151.25 ± 5.25^{b}	45.45 ± 0.56^{b}	15.40 ± 0.05^{b}
group (CCL ₄)	1			,
Positive control	209.00 ± 8.33^{cb}	$152.67 \pm 1.67^{\rm cb}$	$35.41 \pm 4.83^{\circ}$	17.28 ± 0.31^{cb}
group (standard				
drug silymarin) +				
CCl ₄				
Treatment group	$198.33 \pm 1.33^{\rm db}$	122.33 ± 6.36^{d}	34.10 ± 5.40^{dc}	21.04 ± 0.22^{dc}
$(200 mg/kg) + CCl_4$				
Treatment group	135.00 ± 20.50^{e}	125.33 ± 5.36^{ed}	32.82 ± 3.33^{ec}	21.41 ± 0.56^{ec}
$(400 \text{mg/kg}) + \text{CCl}_4$				
Extract group	92.33 ± 10.53^{ae}	$41.67\pm4.10^{\rm f}$	$12.13 \pm 2.30^{\mathrm{a}}$	$48.89\pm3.78^{\rm f}$
(200mg/kg)				
Extract group	77.50 ± 18.50^{ae}	50.50 ± 8.62^{af}	$9.66\pm4.02^{\mathrm{a}}$	$56.73\pm0.82^{\mathrm{a}}$
(400mg/kg)				
Extract group	77.00 ± 10.69^{a}	51.00 ± 8.62^{af}	$7.18\pm0.90^{\rm a}$	$55.32\pm0.54^{\rm a}$
(800mg/kg)				

Table 3: Effect of the Methanolic Leaf Extract of *Punica granatum* Biochemical Parameters (Liver Function Test) on Wistar Strain Albino Rats (g) exposed to CCl₄ after 28 days of oral administration.

Values are presented as mean \pm SEM, n = 5

Values with different superscript vertically down the group are significantly different from one another at P < 0.05. Values with the same superscript are not significantly different from one another.

Effect of the Methanolic Leaf Extract of *Punica granatum L*. on some Biochemical Parameters (Kidney Function Test) in serum of Rats exposed to Carbon tetrachloride Table 4 shows that Carbon tetrachloride caused an increase in the serum Urea and Creatinine levels and abnormalities (Rise and fall) in the Electrolyte levels compared to control. The plant extract

Print ISSN: ISSN 2631-567X

Online ISSN: ISSN 2631-5688

Website: https://www.eajournals.org/

Publication of the European Centre for Research Training and Development-UK

was able to restore the concentrations to levels similar to that of the control group at different doses of the extract administration.

administration.					
Groups	Urea (mg/dl)	Creatinine (mg/dl)	Na ⁺	K ⁺	HCO ₃ -
Normal control group	$10.74 \pm 1.22^{\rm a}$	$0.31\pm0.21^{\rm a}$	$139.33\pm0.33^{\mathrm{a}}$	$3.10\pm0.06^{\rm a}$	26.00 ± 0.58^a
Negative control group (CCL ₄)	47.22 ± 6.10^{b}	$1.61\pm0.17^{\rm a}$	136.50 ± 0.29^{b}	$3.50\pm0.06^{\text{b}}$	20.00 ± 0.58^{b}
Positive control group (standard drug silymarin) + CCl ₄	30.17 ± 2.21°	2.96 ± 1.97^{cb}	$143.50 \pm 0.29^{\circ}$	3.68 ± 0.20^{cb}	$23.00\pm0.58^{\circ}$
Treatment group (200mg/kg) + CCl ₄	22.82 ± 2.32^{dc}	0.74 ± 0.08^{a}	138.50 ± 0.29^{ad}	3.00 ± 0.06^a	$25.50\pm0.58^{\text{ac}}$
Treatment group (400mg/kg) + CCl ₄	$20.72\pm1.20^{\mathrm{ac}}$	0.70 ± 0.04^{a}	139.00 ± 0.58^a	$4.40\pm0.11^{\text{d}}$	22.50 ± 0.87^{dc}
Extract group (200mg/kg)	$15.27\pm1.38^{\mathrm{ac}}$	$0.52\pm0.09^{\rm a}$	137.00 ± 1.15^{db}	$3.90\pm0.06^{\text{ec}}$	25.50 ± 0.29^{a}
Extract group (400mg/kg)	13.31 ± 0.00^{ac}	$0.33\pm0.10^{\rm a}$	$143.00\pm1.00^{\text{ec}}$	3.45 ± 0.15^{ab}	22.50 ± 1.50^{ebc}
Extract group (800mg/kg)	$15.01 \pm 1.49^{\mathrm{ac}}$	0.69 ± 0.15^{a}	138.50 ± 0.87^{ad}	$4.45\pm0.14^{\rm fd}$	25.00 ± 1.15^{ac}

 Table 4: Effect of the Methanolic Leaf Extract of *Punica granatum* Biochemical Parameters

 (Kidney Function Test) on Wistar Strain Albino Rats exposed to CCl4 after 28 days of oral

 administration

Values are presented as mean \pm SEM, n = 5

Values with different superscript vertically down the group are significantly different (p < 0.05)

Effect of the Methanolic Leaf Extract of *Punica granatum* on Hematological parameter (Hemoglobin) on serum of Rats exposed to Carbon tetrachloride

Administration of Carbon tetrachloride caused a significant decrease in the hemoglobin level due to damage caused to the cells by either inhibiting or decreasing the synthesis of the hemoglobin. The methanolic leaf extract of *Punica granatum L*. thus increased the hemoglobin levels to a value similar to that of the control group (P<0.05) by deteliorating the effect of carbon tetrachloride as shown in Figure 1.

Print ISSN: ISSN 2631-567X

Online ISSN: ISSN 2631-5688

Website: https://www.eajournals.org/

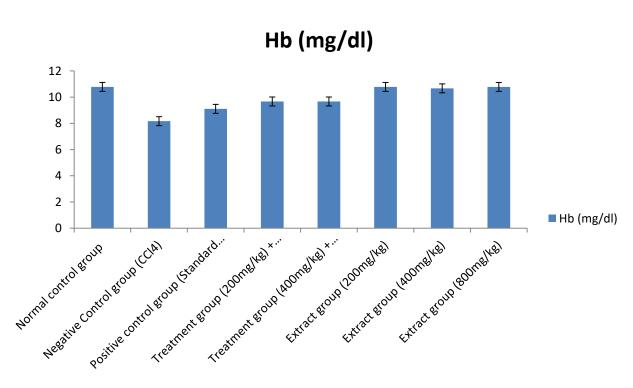

Publication of the European Centre for Research Training and Development-UK

Figure 1.0

Effect of *Punica granatum* Methanolic Leaf Extract on Hematological parameter (Hemoglobin) in Rats exposed to carbon tetrachloride after 28days of extract administration.

Effect of the Methanolic Leaf Extract of *Punica granatum* on Organ Weight (Liver and Kidney).

Table 5 showed that there is significant difference in all the groups.

	Liver		Kidney	
Groups	Absolute Organ Weight	Relative Organ Weight	Absolute Organ Weight	Relative Organ Weight
Normal control group	3.87±0.16 ^a	3.17±0.21ª	0.89±0.05ª	0.70 ± 0.02^{b}
Negative control group (CCL ₄)	4.28±0.34ª	3.21±0.06 ^b	0.75±0.12ª	0.56±0.01ª
Positive control group (standard drug silymarin) + CCl ₄	4.07±0.42 ^a	2.91±0.07 ^b	0.71±0.09 ^a	0.50±0.01 ^b

Print ISSN: ISSN 2631-567X

Online ISSN: ISSN 2631-5688

Website: https://www.eajournals.org/

	Publication of th	ne European Centre fo	or Research Training	and Development-UK
Treatment group (200mg/kg) +	4.79±0.18 ^a	4.48±0.21 ^a	0.96±0.03ª	0.89±0.04ª
CCl ₄ Treatment group (400mg/kg) +	4.88±0.11ª	4.25±0.12 ^a	1.05±0.07 ^a	0.90±0.01 ^b
CCl ₄ Extract group (200mg/kg)	3.71±0.16 ^a	3.04±0.95 ^b	0.98±0.09ª	$0.82{\pm}0.03^{a}$
Extract group (400mg/kg)	4.77 ± 0.48^{a}	3.32 ± 0.46^{b}	0.88±0.12 ^a	0.55 ± 0.00^{a}
Extract group (800mg/kg)	3.41±0.13 ^a	3.05±0.07 ^a	$0.79{\pm}0.05^{a}$	0.79 ± 0.05^{a}

Values are expressed as mean ±SEM, n=3

Values with different superscript along the raw are significantly different (P<0.

Plate 4.1: Histopathology of the Liver

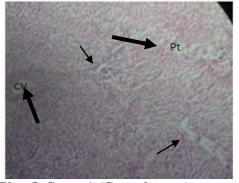

Plate I: Group A (Control group) Photomicrograph of Rat liver showing Portal Triad (Pt) and Central Vein (CV) and clear sinosides. No histopathological effect. H&E ×100.

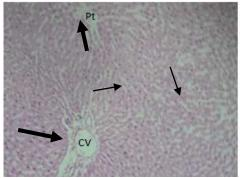

Plate III: Group C (Positive control group)

Photomicrograph of Rat liver showing Portal Triad (Pt) and Central Vein (CV) and mild sinosidal haemorrhage. H&E ×100.

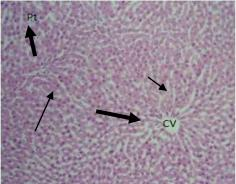

Plate V: GROUP E (Treatment group 400mg/kg) Photomicrograph of Rat liver showing Portal Triad (Pt) and Central Vein (CV) and clear sinosides. No histopathological effect. H&E ×100.

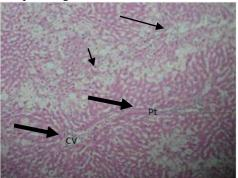

Plate II: Group B (Negative control group)

Print ISSN: ISSN 2631-567X

Online ISSN: ISSN 2631-5688

Website: https://www.eajournals.org/

Publication of the European Centre for Research Training and Development-UK

Photomicrograph of Rat liver showing Portal Triad (Pt), Central Vein (CV), Sinosidal haemorrhage and multi-binocular cells (small arrows) H&E ×100.

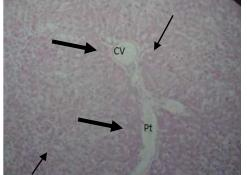

Plate IV: GROUP D (Treatment group 200mg/kg) Photomicrograph of Rat liver showing Portal Triad (Pt) and Central Vein (CV) and clear sinosides. No histopathological effect. H&E ×100.

Plate 4.2: Histopathology of the Kidney

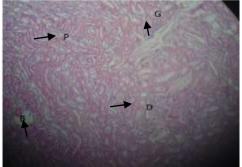

Plate I: Group A (Normal control group) Photomicrograph showing normal features. That is no significant damage detected. Indicators: Bowman's capsule (B), glomerulus (G), proximal collecting tubule (P), distal collecting tubule (D). H&E ×100.



Plate II: Group C (Positive control group) Photomicrograph showing mild interstitial inflammation, mild glomerula degeneration. Indicators: Bowman's capsule (B), glomerulus (G),

proximal collecting tubule (P), distal collecting tubule (D). H&E $\times 100$.

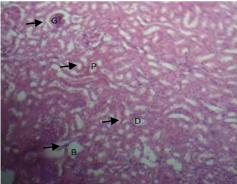

Plate V: Group E (Treatment group 400mg/kg) Photomicrograph showing normal features. That is no significant damage detected. Indicators: Bowman's capsule (B), glomerulus (G), proximal collecting tubule (P), distal collecting tubule (D). H&E ×100.

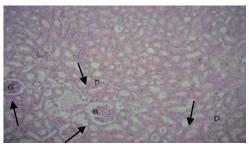

Plate II: Group B (Negative control group) Photomicrograph showing interstitial inflammation, glomerula degeneration. Indicators: Bowman's capsule (B), glomerulus (G), proximal collecting tubule (P), distal collecting tubule (D). H&E ×100.

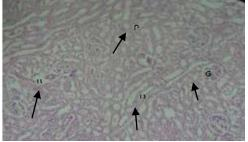

Plate IV: Group D (Treatment group 200mg/kg) Photomicrograph showing normal features. That is no significant damage detected. Indicators: Bowman's capsule (B), glomerulus (G), proximal collecting tubule (P), distal collecting tubule (D). H&E ×100.

Print ISSN: ISSN 2631-567X

Online ISSN: ISSN 2631-5688

Website: https://www.eajournals.org/

Publication of the European Centre for Research Training and Development-UK

DISCUSSION

The leaf extract of *Punica granatum* Linn. did not show any toxic effects because doses up to 5000 mg/kg did not cause death or alter the behaviour of normal animals. According to Lorke's (1983), any substance that is not toxic at 5000 mg/kg is considered relatively safe. The plant extract was therefore considered to be safe at doses tested as shown in Table 1.

The value of the liver function test depends on the specificity for damage as well as their sensitivity (Okonkwo *et al.*, 1997, Sodipo *et al.*, 2009). Although, serum levels of both AST and ALT become elevated when disease processes affect the liver integrity, ALT is the more liver specific enzyme and therefore generally more specific to changes in activity levels than AST (Kachmar and Moss, 1976; Sodipo *et al.*, 2009). Also, AST is highly concentrated in several tissues including the heart, muscle, liver, skeletal muscle and kidney while ALT has its highest concentration in the liver (Kaneko and Cornelius, 1971; Wilkinson, 1976; Okonkwo *et al.*, 1997; Nduka, 1997; Mayne, 1998; Atangwho *et al.*, 2007, Sodipo *et al.*, 2009). Therefore, a measure of ALT in serum is of greater diagnostic specificity in confirming or excluding liver damage. Since the decrease in ALT in this study was significant after 28 days of administration compared with the control, then there may not be any likelihood of liver damage by the methanolic leaf extract of *Punica granatum*.

The kidney is responsible for filteration of the blood, and when there is a problem with the kidney, urea and creatinine which are supposed to be filtered into the urine accumulates in the blood (Al-Yahya *et al.*, 2013, Mahmoud *et al.*, 2015). The increase in the levels of serum Creatinine could be due to impaired urine formation or excreation, irrespective of wether the causes are prerenal, renal or post renal in origin (Kaplan *et al.*, 1988; Gidado *et al.*, 2001).The concentration of urea and creatinine in the serum of Rats administered Carbon tetrachloride drastically increased. *Punica granatum* leaf extract lowered the serum urea and creatinine concentrations to levels similar to those of the control group.

Similarly, there were significant differences in Hb concentration as observed between control and treated groups as shown in Figure 1. Hb was determined in rats due to their roles in providing reliable information concerning haematological changes toxicants could cause. Hb concentration has been associated with health indices and is of diagnostic significance in routine clinical evaluation of the state of health (Muyibi *et al.*, 2000). According to (Onyeyilli *et al.*, 1998), administration of an agent can result in loss of blood cells and/or inhibition of blood cell synthesis and decrease in such hematological parameters in experimental animals has been associated with anemia. The above result suggests the nontoxicity of *Punica granatum* leaf extract in Rats. A similar observation was reported by (Ping *et al.*, 2013), after oral administration of *Euphorbia hirta, Cacia papaya, Petrooselinum crispum, and Lygodium flexuosum*.

There were no significant changes in organ weight and relative organ weight of liver and kidney with respect to the body weight as well (Table 5). (Kluwe, 1981) documented that the increase in

International Journal of Dentistry, Diabetes, Endocrinology and Oral Hygiene, 5(2) pp,15-30, 2023 Print ISSN: ISSN 2631-567X

Online ISSN: ISSN 2631-5688

Website: https://www.eajournals.org/

Publication of the European Centre for Research Training and Development-UK

organ weight had been observed to be a relative sensitive indicator of nephrotoxicity. Thus, *Punica granatum* leaf extract did not induce any toxic effect on the liver and kidney going by this indicator. Histopathological studies revealed no abnormalities in liver and kidney in treated Rats. The liver tissue displayed normal hepatocytes without any enlargement in sinusoidal vein, central vein, and portal triad in all treated groups compared to control (Plate 1). Similar type of observation was also seen by (Bello *et al.*, 2016) in Rat liver. Kidney micrograph revealed normal architecture of glomerulus and Bowman's capsules with no degeneration, necrosis, or inflammation (Plate 2), which are comparable with the study made by (Ping *et al.*, 2013) and (Nabukenya *et al.*, 2014). Thus, histological evaluation indicated that the extract did not have any adverse effect on morphology of the tissues and these observations supported the biochemical results mentioned above. Therefore, it is concluded that *Punica granatum* leaf extract did not produce any toxic effect in Wistar Albino Rats.

CONCLUSIONS

This study shows that the methanolic leaf extract of *Punica granatum* can ameliorate liver and kidney damage posed by exposure to Carbon tetrachloride.

Recommendation

It is recommended that further studies should be carried out to on the hematological effects of this plant.

References

- Akhlaghi M, and Band B. (2009). Mechanisms of flavonoids protection against myocardial ischemia reperfusion injury. *Journal of Molecular cell Cardiol*; 46:309-317.
- Al- Yahya M, Mthana R, Al-Said M, Al-Doasri M, Al-Musayeib N, Al-Sohaibani M, Parvez M.K, and Rafatullah S. (2013). Alternative of CCL₄-induced oxidative stress and hepatonephrotoxicity by Saudi Sidr honey in rats. *Exid-based compl Alt Med.* 2013: 1-10.
- Arun N, and Singh D. P. (2012). *Punica granatum:* a review on pharmacological and therapeutic properties. *International Journal of Pharmaceutical Science and Res*; 3: 1240–1245.
- Atangwho I. J, Ebona P. E, Egbung G. E, Eteng M. U, and Eyong E. U. (2007). Effect of *Veronia amygdalina* Del. on liver function in alloxan-induced hyperglycaemic rats. *Journal of Pharmacy and Biological Research*, 4 (1): 25-31.
- Bello I, Bakhouri A. S, Tabana Y. M, Hindi B. A, Mansoub M. A. A, Mahmud R, and Asmawi M. Z. (2016). Acute and sub-acute toxicity evaluation of the methanolic extract of *Alstonia scholaris* stem bark. Medical Sciences, 4,4.
- Blass K. G, Thiebert R. J, and Lam L. K. (1974). A study of the mechanism of the Jaffe reaction. *Journal of Clincal Chemistry and Clinical Biochemistry*, 12: 336-343.

Brown B. A. (1976). Haematology Principles and procedures. 2^{nd} Ed. Lea and Febiber. Philadelphia pp 56 – 81.

Coles E. H. (1986). Veterinary clinical pathology. 2nd Ed. W. B. Saunders Co., pp. 110 –

Print ISSN: ISSN 2631-567X

Online ISSN: ISSN 2631-5688

Website: https://www.eajournals.org/

Publication of the European Centre for Research Training and Development-UK

111.

- Davidson and Henry. (1979). Clinical Diagnosis by laboratory method, ELBS New York pp340-500.
- Delanghe J, De Slypere, J. P, De Buyere M, Robbrecht J, Nieme R, and Vermeulen A. (1989). Normal reference values for creatinine, creatine and creatine are lower in vegetarians. Clinical Chemistry, 35: 1802-1803.
- Doumas B. T. (1971). Standards for total protein assays- a collaborative study. *Clinical Chemistry*, 21: 1159–1166.
- Gidado, A., J. Y. bashirat, G. M. Gana, A. A. Ambi, M. A. Milala and H. Zanna. (2001). Effects of aqueous extract of the seed of *Datura stramonium* on some indices of liver and kidney function in rats. *Nigerian Journal Exp. Of Applied Biology.*, 2: 123-127.
- Jaeger J. J, and Hedegaard H. (2003). Liver function tests: In the Danish Hepatitis c website. http://home3. inet.tele.dk/omni/alttest.html.
- Jeon T. I, S. G. Hwang, N. G. Park, Y. R. Jung, S. I. Shin, S. D. Choi, and D. K. Park. (2003). Antioxidative effect of chitosan on chronic carbon tetrachloride induced hepatic injury in rats. *Toxicology* 187: 67-73.
- Jurenka J. (2008). Therapeutic applications of pomegranate (punica granatum L.): a review. *Alt Medical Review*. 13: 128–131, 137–138, 141.
- Kachmar J. F. and Moss D.W. (1976). Enzymes (Transaminases). In: Fundamental of Clinical Chemistry W. E. Nobert and N.W. Teitz, eds, W.B.
- Kaneko J. J. and Cornelius C.E. (1971). Clinical Biochemistry of Domestic Animals. 2nd Edn. Academic Press, New York. pp 20-25.
- Kaplan, L. A, L. L. Szabo and E. K. Opherin. (1988). Clinical chemistry interpretation and techniques, 3rd Edition., Lea and Febiger, Philadelphia, pp: 112-231.
- Klein B, Read P. A, and Babson A. L. (1960). Rapid method for the quantitative determination of serum alkaline phosphatase. *Clinical Chemistry*, 12(18): 482-490.
- Kluwe W. M. (1981). Renal function test as indicators of kidney injury in subacute toxicity studies. *Toxicology and Applied Pharmacology*, 57, 414-424.
- Kumaravelu P. D. P, Dakshinamoorthy S, Subramaniam H, Devaraj, and N. S. Devaraj. (1995). Effect of eugenol on drugmetabolizing enzymes of carbon tetrachloride-intoxicated rat liver. *Biochemical Pharmacology*. 49: 1703-1707.
- Lorke D (1983). A New Approach to Tropical Acute Toxicity Testing. Arch. Toxicol., 53: 275-287.
- Mahmoud M. A, Ahmed R. R, Soliman H. A, and Salah M. (2015). Ruta graveolens and its active constituent rutin protect against diehtylnitrosamine-induced nephrotoxicity through modulation of oxidative stress. JAPS; 5(10):016-21.
- Marhari O. Y, and Dewi K. K. (2014). Khasiat ajaib delima. 1st ed. Jakarta: Padi; p. 1–5, 23–24, 63.
- Mayne P. D. (1998). Clinical Chemistry Diagnosis and treatment, 6th edition. London, UK: Arnold International Pp. 199-204.
- Mkri Z, Muda W, and Kasmur M. (2011). Histopathology Laboratory Work Procedure & Safety Guidelines.

Print ISSN: ISSN 2631-567X

Online ISSN: ISSN 2631-5688

Website: https://www.eajournals.org/

Publication of the European Centre for Research Training and Development-UK

- Munirah Abd Razzak, (2011). *punica Granatum Bicara* Al-Qur'an Al-Hadith *Dan sains perubatan Modern*, Jurnal Al-Bayan, bil. 9 (1), Universiti Malaya: Jabatan Al-Qur'an dan Al-Hadith, Akademi Pengajian Islam.
- Muyibi S. A, Olorode B. R, Onyeyili P. A, Osunkwo U. A, Mohammad B. Y, and Ajagbonna O.
 P. (2000). Haematological and histopathological changes of *Cassia occidentalis* Leaves Extract in Rats. *Nigerian Journal Nation of Medical.* 4: 48 52.
- Nabukenya I, Rubaire-Akiiki C, Mugizi D, Kateregga J, Olila D, and Hoglund J. (2014). Sub-acute toxicity of aqueous extracts of *Tephrosia vogelii, Vernonia amygdalina* and *Senna accidentalis* in rats. Natural products chemistry and Research, 2, 143. Doi: 10.4172/2329-6836.1000143.
- Nduka N. (1997). Clinical Biochemistry for Students of Chemical Pathology. 1st Edn. Longman Nigeria Plc, Lagos. Pp 122-123.
- Okonkwo P. O, Edagha B. and Ogbe R. J. (1997). Enzymes as markers of liver damage in apparently healthy alcohol drinkers resident in Vom community. *International Journal of Biosciences*, 2(4), 90-95
- Onyeyilli P. A, Iwuoha C. L. and Akinniyi J. A. (1998). Chronic toxicity study of *Ficus platyphtlla* blume in rats. *West African Journal of Pharmacologyy and Drug Research*, 14, 27-30.
- Ping K. Y, Darah I. Chen Y, Sreeramanan S, and Sasidharan S. (2013). Acute and sub-acute toxicity study of *Euphobia hirta L*. methanol extract in rats. *BioMed Research International*, 182064. Doi: 10.1155/2013/182064.
- Prashanth D, Asha M. K, and Amit A. (2001). Antibacterial activity of *Punica granatum*. Fitoterapia. 72: 171–173.
- Reitman S. and Frankel S. (1957). A colorimetric method for determination of serum glutamic oxaloacetic and glutamic pyruvic transaminases. *American Journal of Clinical Pathology*, 28: 56-62.
- Searcy R. L, Reardon J. E, and Foreman J. A. (1967). A new photometric method for serum urea nitrogen determination. *American Journal of Medical Technology*, 33: 15-20.
- Sodipo O. A, Abdulrahman F. I, Sandabe U. K, and Akinniyi F. I. (2009). Effect of Solanum macrocarpum Linn. on biochemical liver function in diet induced hypercholesterolaemic rats. *Nigerian Veterinary Journal*, 30: 1-8.
- Spancer C. O. N, Sunday J. J, Teslimat E. A, Kazeem O. A, Eguagie O. O, and Akinola A. A. (2011). Comparative effects of aqueous and ethanolic leaf extracts of Gongronema latifolium on serum lipid and liver biomarkers of normal male rats. *Asian Journal of Biological Science*, 4: 540-547.
- Suranto A. (2011). Terbukti pome tumpas penyakit. 1st ed. Jakarta: Pustaka Bunda; Pp. 1–15, 31– 33.
- Tietz N, Pruden L. E, and Andersen S. (1996). Electrolytes: In Tietz Fundamentals of Clinical Chemistry, 2nd Ed. WB Saunders Company, U.S.A., Pp 721-738.
- Visen P, Saraswat B, and Dhawan B. (1998). Curative effect of picrolive on primary cultured rat hepatocytes against different hepatotoxins: an *in vitro* study. *Journal of Pharmacological toxicological Methods*. 40:173-9.

Print ISSN: ISSN 2631-567X

Online ISSN: ISSN 2631-5688

Website: https://www.eajournals.org/

Publication of the European Centre for Research Training and Development-UK

- Wilkinson J. H. (1976). The Principles and Practice of Diagnostic Enzymology. Edward Arnold Press, London. Pp 87-95-129-138; 303.
- Yasoubi P. (2007). Total phenolic contents and antioxidant activity of pomegranate (*Punica granatum* L.) peel extracts. *Journal of Agriculture Science and Technology*. 9: 35–42.